

# G1020: A Benchmark Retinal Fundus Image Dataset for Computer-Aided Glaucoma Detection

Muhammad Naseer Bajwa  
*Technische Universität Kaiserslautern*  
*German Research Center for Artificial Intelligence GmbH (DFKI)*  
Kaiserslautern, Germany  
0000-0002-4821-1056

Gur Amrit Pal Singh  
*Technische Universität Kaiserslautern*  
*German Research Center for Artificial Intelligence GmbH (DFKI)*  
Kaiserslautern, Germany  
0000-0002-6458-9315

Wolfgang Neumeier  
*Ophthalmology Clinic*  
Kaiserslautern, Germany  
dr.neumeier-kl@web.de

Muhammad Imran Malik  
*National University of Science and Technology (NUST)*  
*National Center of Artificial Intelligence*  
Islamabad, Pakistan  
0000-0002-8079-5119

Andreas Dengel  
*Technische Universität Kaiserslautern*  
*German Research Center for Artificial Intelligence GmbH (DFKI)*  
Kaiserslautern, Germany  
0000-0002-6100-8255

Sheraz Ahmed  
*Smart Data and Knowledge Services*  
*German Research Center for Artificial Intelligence GmbH (DFKI)*  
Kaiserslautern, Germany  
0000-0002-4239-6520

**Abstract**—Scarcity of large publicly available retinal fundus image datasets for automated glaucoma detection has been the bottleneck for successful application of artificial intelligence towards practical Computer-Aided Diagnosis (CAD). A few small datasets that are available for research community usually suffer from impractical image capturing conditions and stringent inclusion criteria. These shortcomings in already limited choice of existing datasets make it challenging to mature a CAD system so that it can perform in real-world environment. In this paper we present a large publicly available retinal fundus image dataset for glaucoma classification called G1020. The dataset is curated by conforming to standard practices in routine ophthalmology and it is expected to serve as standard benchmark dataset for glaucoma detection. This database consists of 1020 high resolution colour fundus images and provides ground truth annotations for glaucoma diagnosis, optic disc and optic cup segmentation, vertical cup-to-disc ratio, size of neuroretinal rim in inferior, superior, nasal and temporal quadrants, and bounding box location for optic disc. We also report baseline results by conducting extensive experiments for automated glaucoma diagnosis and segmentation of optic disc and optic cup.

**Index Terms**—Retinal Fundus Images, Glaucoma Detection, Computer-Aided Diagnosis, Glaucoma Dataset, Medical Image Analysis, Artificial Intelligence in Medical Imaging

## I. INTRODUCTION

Computer-Aided Diagnosis (CAD) of ocular diseases is receiving a lot of attention from research community due to its far-reaching benefits of providing swift and accurate large-scale screening as well as reducing physicians' workload in routine clinical setup [1]. Machine Learning (ML) and Deep Learning (DL) based techniques are commonly used to automatically detect various ocular diseases like glaucoma [2],

diabetic retinopathy [3], Age-related Macular Degeneration (AMD) [4] and many other retinal disorders [5]. Recently, it has been shown that Retinal Fundus Images (RFIs) can be used to detect many non-ocular diseases as well like Type-II diabetics [6], anaemia [7], and cardiovascular risks [8]. For automated glaucoma detection, different image modalities and clinical tests are used, for instance, RFIs [9], Optical Coherence Tomography (OCT) [10], and Visual Field Tests (VFTs) [11]. However, fundus imaging is the most common and inexpensive imaging technique [12] for large-scale screening of various retinal diseases.

Most of the publicly available RFI datasets have only a few hundred images (see section II). These datasets are collected with many imaging constraints like centralizing Optic Disc (OD) [13] or macula and removing images containing certain artefacts [14]. Since the most important application of automated glaucoma detection is cost-effective and large-scale screening [15] of general population, these automated solutions should be able to perform well in real-world scenarios with fundus images taken in day-to-day practice without many constraints [16]. Removing images that do not conform to strict inclusion criteria for example, from the available datasets might result in a CAD that works exceptionally well in controlled *laboratory* environment but might fail in routine screening or clinical workflow.

In this paper we present a new publicly available RFI dataset called G1020<sup>1</sup> for segmentation of OD and Optic Cup (OC) and detection of glaucoma. This dataset contains images taken under realistic conditions without many imaging constraints and, as a result, is fairly representative of real-world fundus imaging practices. We provide ground truth annotations for

This work is partially funded by National University of Science and Technology (NUST), Pakistan through Prime Minister's Programme for Development of PhDs in Science and Technology, BMBF project DeFuseNN (01IW17002), and NVIDIA AI Lab (NVAIL) programme.

<sup>1</sup>Link to the dataset will be provided after acceptance of the paper.

OD and OC segmentation, bounding box coordinates for OD localization, vertical Cup-to-Disc Ratio (CDR), and size of neuroretinal rim in Inferior, Superior, Nasal and Temporal quadrants to see if ISNT rule is followed. We also provide gold standard clinical diagnosis for glaucoma and many other ocular disorders. We believe that this challenging dataset can be used as a benchmark dataset to train robust algorithms for glaucoma detection capable of performing in the field or in clinics.

## II. RELATED WORK

In this section we first present some of the largest publicly available RFI datasets for glaucoma detection and segmentation of OD and OC. Later, we survey a handful of contemporary works involving segmentation and classification tasks using these and other datasets.

### A. Existing RFI Datasets

1) *ORIGA*: Online Retinal fundus Image database for Glaucoma Analysis and research (ORIGA) [13] is one of the largest and most commonly used dataset for glaucoma detection made public since 2010. This dataset consists of 650 images (168 glaucoma, 482 healthy) collected by Singapore Eye Research Institute between 2004 and 2007. The dataset provides class labels for healthy and glaucoma, OD and OC contours and CDR values for each image.

2) *RIM-ONE*: This small dataset [17] consists of 169 high resolution RFIs collected at three Spanish hospitals. Each image is classified as healthy, early glaucoma, moderate glaucoma, deep glaucoma or ocular hypertension. Additionally, it provides OD segmentation annotations to evaluate OD detection algorithms.

3) *RIGA*: Retinal fundus Images for Glaucoma Analysis (REGA) [18] consists of 750 images taken from Messidor dataset [19] and two clinic in Saudi Arabia. This dataset provides OD and OC boundary annotations; however, it does not provide any diagnosis with regards to glaucoma.

4) *REFUGE*: REtinal FUNDus Glaucoma Chalenge (RIGA) [20] is the largest and one of the latest RFI datasets publicly available for glaucoma detection. It was made public in 2018 as a grand challenge and consists of 1200 fundus images with ground truth segmentation of OD and OC and clinical glaucoma labels. Despite large size of this dataset, this dataset is highly unbalanced towards healthy class as it contains only 120 glaucoma images.

5) *ACRIMA*: This new dataset [14] consists of a total of 705 fundus images with 396 glaucoma images and 309 normal images taken with centred optic disc. The dataset does not provide any annotations for OD and OC segmentation. Relatively balanced proportion of normal and glaucomatous images in this dataset makes it particularly suitable for training DL based classifiers.

### B. Optic Disc and Optic Cup Segmentation

Almazroa et al. [21] devised an image processing based heuristic algorithm for optic disc segmentation using RIGA

dataset, which was later made public [18]. Their algorithm achieved an accuracy of 83.9% for marking the OD area and centroid. Al-Bander et al. [22] used a U-Net [23] like dense fully connected Convolutional Neural Network (CNN) for OD and OC segmentation and evaluated their method on 1129 RFIs from five public datasets. Their method was shown to be invariant to population demography, camera models, and other ocular diseases. They outperformed the state-of-the-art on two datasets and gave competitive results on two datasets without training on these four datasets. Fu et al. [24] attempted to jointly segment OD and OC. They modified faster R-CNN [25] by replacing its Region Proposal Network (RPN) with two networks named Disc Proposal Network (DPN) and Cup Proposal Network (CPN). They tested their proposed network on publicly available ORIGA dataset and 1676 image of a private dataset called SCES [26], and outperformed state-of-the-art methods for joint segmentation of OD and OC.

### C. Glaucoma Classification

Raghavendra et al. [27] used 1426 private RFIs to train and test an 18-layer Deep Neural Network (DNN) and achieved 95.6% accuracy, 95.5% sensitivity and 95.7% specificity for glaucoma classification. In a large and comprehensive study using around 40,000 RFIs, Li et al. [15] evaluated the performance of inception v3 for detecting referable Glaucomatous OpticNeuropathy (GON). They defined GON as vertical CDR greater than 0.7. They achieved 92.9% accuracy and 98.6% Area Under the Curve (AUC) with 95.6% sensitivity and 92.0% specificity. They found that the leading reason for false positive results was presence of other eye conditions in the fundus images. Al-Bander et al. [28] used 455 images of RIM-ONE v2 dataset and extracted discriminating features using DNN before classifying them using Support Vector Machine (SVM). They obtained 88.2% accuracy, 85% sensitivity and 90.8% specificity.

## III. DATASET DESCRIPTION

The images in G1020 are collected at a private clinical practice in Kaiserslautern, Germany between year 2005 and 2017 with 45-degree field of view after using dilation drops. The records were subsequently anonymised and random unique patient identifiers were assigned to each record. Because the images are collected retrospectively and are fully anonymised the informed consent of the patients was not required. To achieve a dataset that reflects routine clinical practice at busy healthcare facilities, no specific imaging constraints, like centring of OD or macula, were imposed. Fig. 1 shows density map of OD in all images of G1020 as compared to corresponding density map of ORIGA. It can be seen that images in G1020 dataset have OD at a wider spatial area making post-processing of any segmentation algorithm significantly challenging. The images are stored in .JPG format. In the final dataset released, black background is truncated and only the fundus region is preserved resulting in images of size between  $1944 \times 2108$  and  $2426 \times 3007$  pixels.

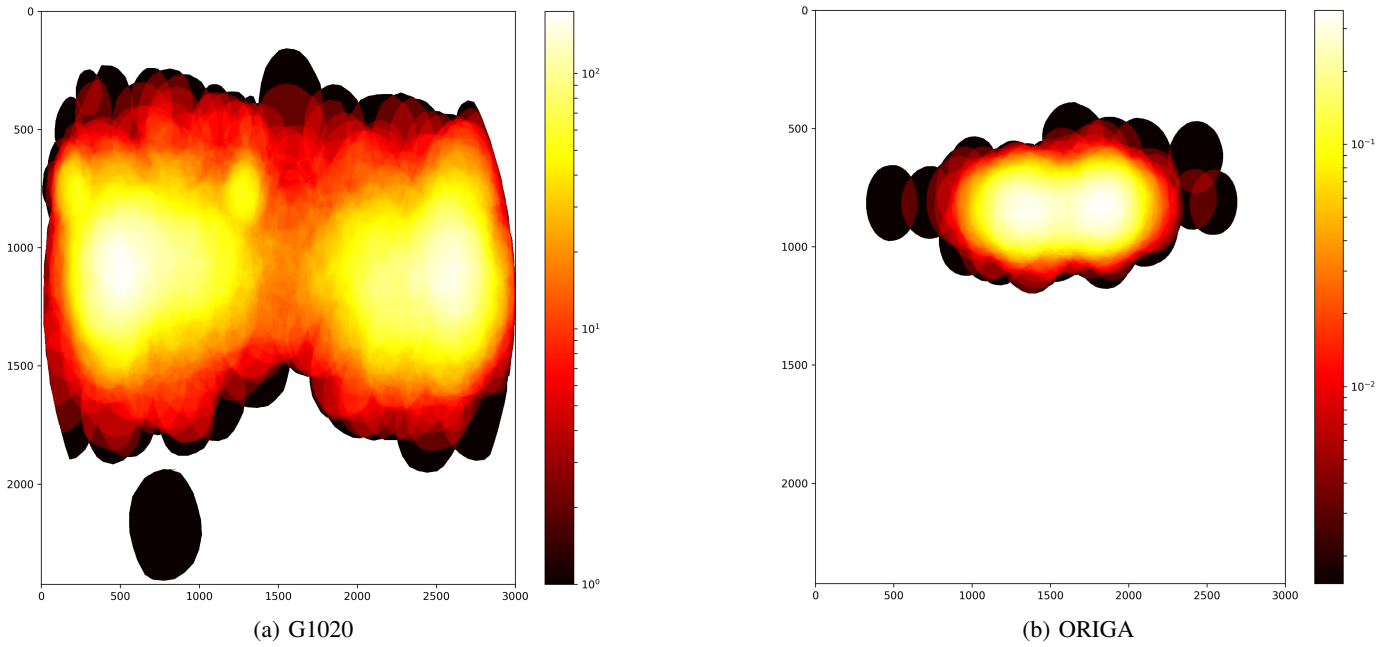

Fig. 1: Density Map of optic disc in G1020 and ORIGA. Optic disc in G1020 is not centralized, making post-processing of segmentation algorithms more challenging.

There are total of 1020 images from 432 patients. Each patient has a minimum of 1 image and maximum of 12 images. Out of 1020 images, 296 images from 110 patients were found to have glaucoma and 724 images from 322 patients were healthy. There was no patient with images belonging to both healthy and glaucomatous class.

Clinical diagnosis is provided for each patient with regards to presence or absence of glaucoma and any other ocular disorder observed. To provide segmentation ground truth, an

expert marked OD and OC boundaries as well as bounding box annotations using *labelme* [29], which is an open source annotation tool developed by MIT. These manual annotations are verified and corrected (if required) by a veteran ophthalmologist with more than 25 years of clinical experience. The annotations are saved in JSON files corresponding to each image. Based on the ground truth annotations for OD and OC, vertical CDR is calculated and size of neuroretinal rim in four quadrants is measured to see if ISNT rule is followed.



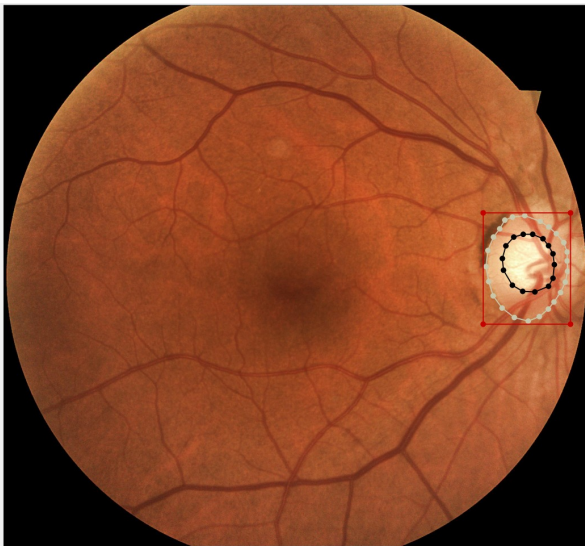

(a) Sample image with all three annotations



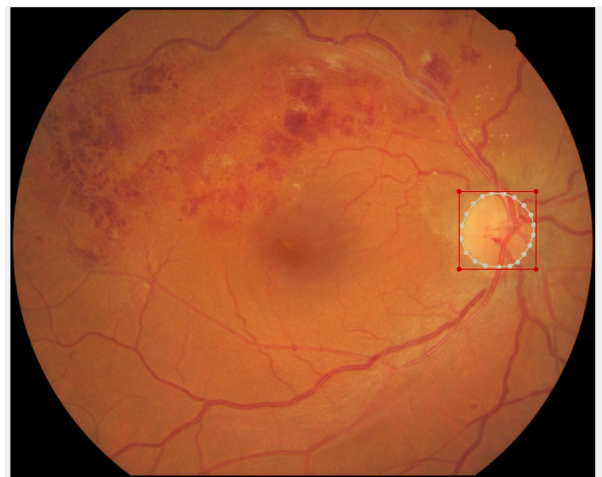

(b) Sample image without optic cup

Fig. 2: Sample images with optic cup (black polygon), optic disc (white polygon) and bounding box (red rectangle) annotations.

In 60 glaucomatous images, OC was not visible whereas 170 healthy images also do not show any visible OC. Fig. 2 shows sample images with OD, OC, and bounding box annotations.

#### IV. EXPERIMENTS AND EVALUATION RESULTS

##### A. Segmentation of OD and OC

We evaluated state-of-the-art segmentation algorithms and image classification networks on our G1020 dataset. For automated segmentation of OD and OC we used Mask R-CNN [30] with ResNet-50 [31] as convolutional backbone pre-trained on ImageNet [32]. We trained separate models for segmentation of OD and OC using all images of ORIGA and evaluated their performance on G1020. Table I summarises segmentation results. We used multiple criteria to consider a detected OD and OC as correct or incorrect. Table I shows results for three such criteria, namely when Intersection Over Union (IOU) between predicted object and ground truth object is  $> 40, 50$  or  $60$ .

TABLE I: Segmentation performance of Mask R-CNN trained using ORIGA and evaluated on G1020 dataset.

	Criterion	Average IOU	Precision	Recall	F1-Score	Specificity
Optic Disc	IOU>0.4	0.8641	0.9920	0.9774	0.9847	0
	IOU>0.5	0.8665	0.9861	0.9716	0.9786	0
	IOU>0.6	0.8719	0.9692	0.9549	0.962	0
Optic Cup	IOU>0.4	0.6496	0.9071	0.9014	0.9042	0.2912
	IOU>0.5	0.6809	0.7812	0.7762	0.7787	0.1485
	IOU>0.6	0.7256	0.5489	0.5752	0.5770	0.0831

To refine our segmentation results, we employed non-maximum suppression (NMS) and got rid of all but one contour with highest probability score. Using correctly predicted OD and OC we then calculate predicted CDR and size of neuroretinal rim in inferior, superior, nasal and temporal quadrants. Mean Absolute Percentage Error (MAPE) between various predicted values and ground truth values is given in Table II.

TABLE II: Mean Absolute Percentage Error (MAPE) of various parameters for correctly detected optic disc and optic cup. STD stands for Standard Deviation.

	Parameter	Mean	STD
Cup Diameter		0.1396	0.1031
		0.0593	0.0692
		0.1674	0.1181
Neuroretinal Rim	Inferior	0.2102	0.217
	Superior	0.2066	0.1278
	Nasal	0.2177	0.1933
	Temporal	0.215	0.1483

##### B. Classification of Glaucoma

After localizing and extracting ODs from the whole fundus images, we used these extracted discs to train inception v3 for classification of healthy and glaucomatous images. We employed 6-fold cross validation with respect to patients to ensure that all images belonging to one patient are in either training set or validation set. The inception model with same

TABLE III: Performance metrics for glaucoma detection on G1020 and ORIGA.

Dataset	Class	Precision	Recall	F1-Score	Specificity
ORIGA	Healthy	0.8578±0.0383	0.9170±0.0208	0.8861±0.0252	0.5581±0.1408
	Glaucoma	0.6947±0.0869	0.5581±0.1408	0.6157±0.1165	0.9189±0.0199
	Total	0.8157±0.0486	0.8246±0.0419	0.8164±0.0476	0.6510±0.1068
G1020	Healthy	0.7150±0.1053	0.8183±0.0289	0.7587±0.0619	0.1946±0.0622
	Glaucoma	0.2894±0.0834	0.1920±0.0637	0.2219±0.0513	0.8183±0.0289
	Total	0.6055±0.094	0.6344±0.0722	0.6080±0.0988	0.3777±0.0502

experimentation setup was also used to classify ORIGA dataset using 5-fold cross validation. Table III shows performance metrics for both datasets. It is evident from the Table that the network was able to classify images from ORIGA with high precision and recall. However, the same network struggled hard against G1020. We believe that the difference between the performance of inception network on these two datasets is correlated with the way these datasets are collected. ORIGA, and most other publicly available RFI datasets impose many constraints on imaging techniques and selection of images into final dataset that the resulting image set is no longer representative of realistic image capturing practices. A DL model trained on such carefully curated datasets could have the ability to perform well in laboratory condition but is likely to be unsuccessful in the field.

To provide deeper insight into the complexity of G1020 dataset and compare it with ORIGA, we analysed image embeddings of both datasets from the final convolutional layer of inception model. We applied Principal Component Analysis (PCA) to obtain two of the most significant principal components and visualized them on 2D plane. Fig. 3 illustrates the results of PCA. We can see that glaucoma images (blue dots) and healthy images (red dots) are fairly separable in ORIGA dataset. However, both classes have huge overlap in latent representation of classifier trained on G1020 images.

Fig. 4 shows Area under Receiver Operator Characteristic (ROC) curve for each individual fold and their mean for both datasets. The network was able to achieve competitive AUC compared to state-of-the-art AUC results on ORIGA classification by Bajwa et al. [9] (AUC = 0.874) and Fu et al. [24] (AUC = 0.851), but suffered from serious performance degradation on G1020.

#### V. CONCLUSION

Most of existing RFI datasets for glaucoma detection are very small in size (a few hundred images) and almost all of them are collected in a very controlled environment. These datasets do not consider practical limitations in imaging and usually exclude images that have other retinal artefacts [14]. It has been reported in the literature that presence of multiple eye diseases degrades the performance of DL algorithms trained on such datasets [22]. Due to these reasons, most of publicly available datasets for glaucoma detection are unable to train a robust CAD system that can perform equally well in real clinical environment. In this paper, we have presented a new large publicly available dataset of RFIs that closely represents fundus imaging in practical clinical routine and

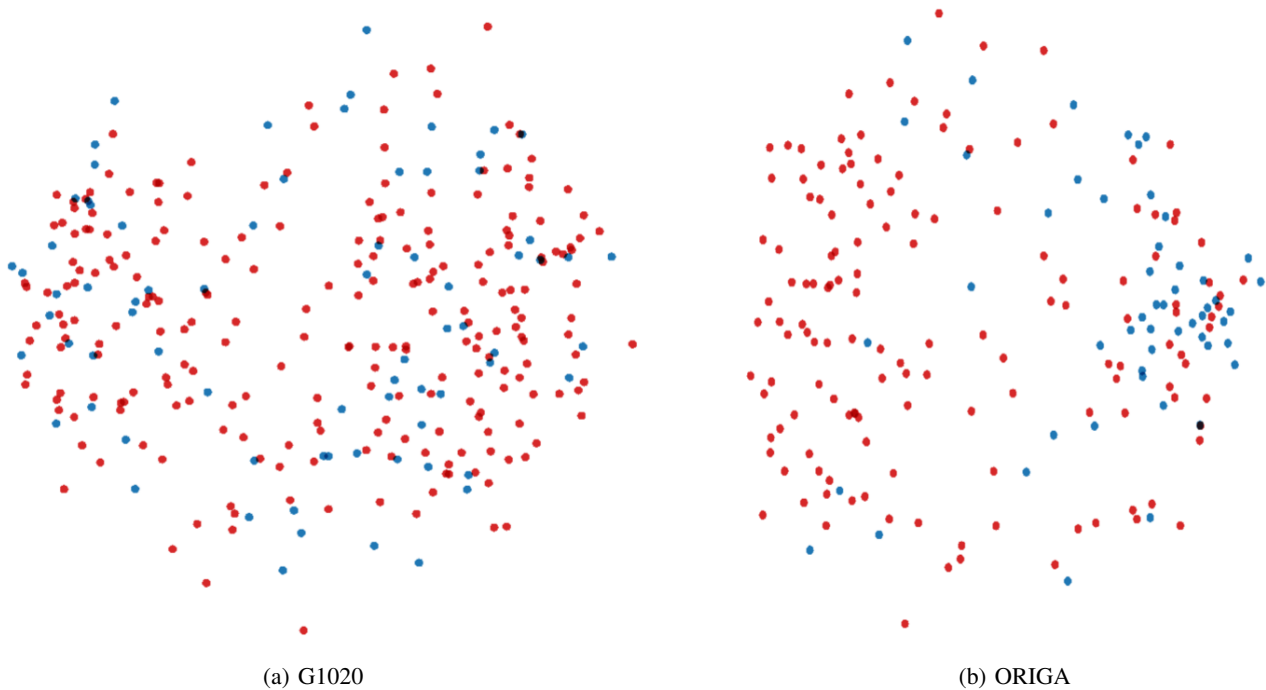

Fig. 3: Visualization of image embeddings on 2D plane after dimensionality reduction using PCA for G1020 and ORIGA. Blue dots represent glaucoma images and red dots represent healthy images.

does not enforce strict inclusion criteria on the captured images. Our initial evaluation of various DL methods for OD and OC segmentation and glaucoma classification highlights challenges that need to be addressed to develop a practical CAD system for swift and reliable glaucoma screening. Our results set a baseline for comparison by future works in this domain. We invite research community to utilize this dataset and evaluate their segmentation and classification algorithms on it.

#### REFERENCES

- [1] Y. Hagiwara, J. E. W. Koh, J. H. Tan, S. V. Bhandary, A. Laude, E. J. Ciaccio, L. Tong, and U. R. Acharya, "Computer-aided diagnosis of glaucoma using fundus images: A review," *Computer methods and programs in biomedicine*, vol. 165, pp. 1–12, 2018.
- [2] T. W. Rogers, N. Jaccard, F. Carbonaro, H. G. Lemij, K. A. Vermeer, N. J. Reus, and S. Trikha, "Evaluation of an ai system for the automated detection of glaucoma from stereoscopic optic disc photographs: the european optic disc assessment study," *Eye*, vol. 33, no. 11, pp. 1791–1797, 2019.

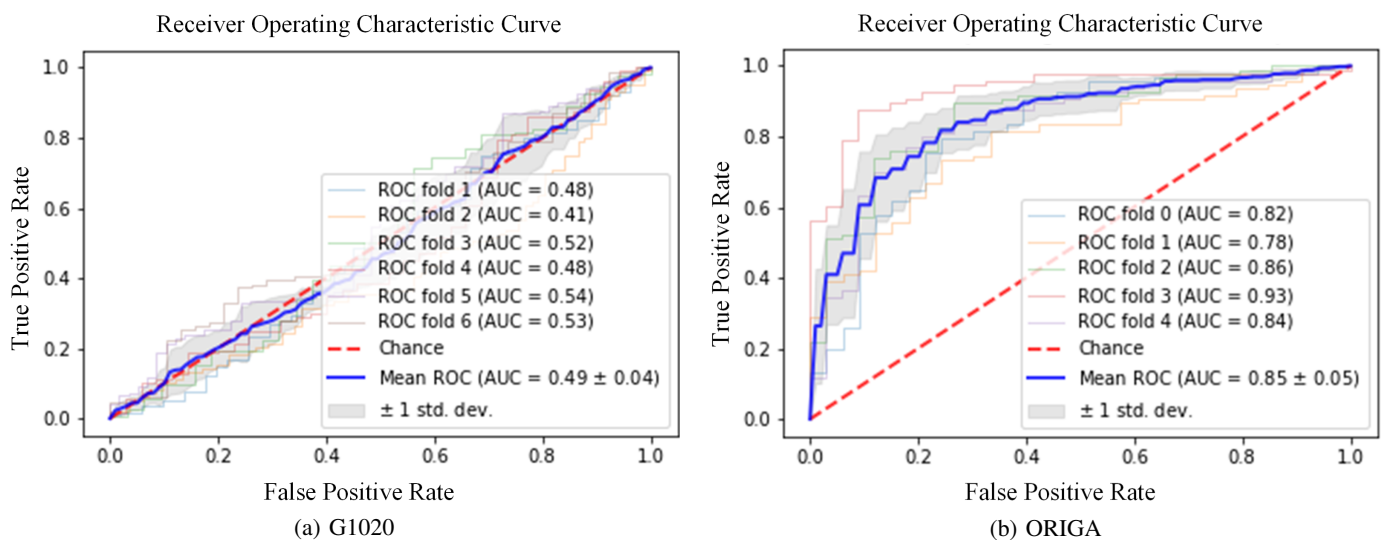

Fig. 4: ROC and AUC for 6-fold G1020 and 5-fold ORIGA datasets.

- [3] M. N. Bajwa, Y. Taniguchi, M. I. Malik, W. Neumeier, A. Dengel, and S. Ahmed, "Combining fine-and coarse-grained classifiers for diabetic retinopathy detection," in *Annual Conference on Medical Image Understanding and Analysis*. Springer, 2019, pp. 242–253.
- [4] E. Peard, R. Megaw, J. Cameron, A. Fleming, B. Dhillon, E. Trucco, and T. MacGillivray, "Automated detection of age-related macular degeneration in color fundus photography: a systematic review," *survey of ophthalmology*, vol. 64, no. 4, pp. 498–511, 2019.
- [5] J. Son, J. Y. Shin, H. D. Kim, K.-H. Jung, K. H. Park, and S. J. Park, "Development and validation of deep learning models for screening multiple abnormal findings in retinal fundus images," *Ophthalmology*, vol. 127, no. 1, pp. 85–94, 2020.
- [6] F. G. Heslinga, J. P. Pluim, A. Houben, M. T. Schram, R. Henry, C. D. Stehouwer, M. J. van Greevenbroek, T. T. Berendschot, and M. Veta, "Direct classification of type 2 diabetes from retinal fundus images in a population-based sample from the maastricht study," *arXiv preprint arXiv:1911.10022*, 2019.
- [7] A. Mitani, A. Huang, S. Venugopalan, G. S. Corrado, L. Peng, D. R. Webster, N. Hammel, Y. Liu, and A. V. Varadarajan, "Detection of anaemia from retinal fundus images via deep learning," *Nature Biomedical Engineering*, pp. 1–10, 2019.
- [8] R. Poplin, A. V. Varadarajan, K. Blumer, Y. Liu, M. V. McConnell, G. S. Corrado, L. Peng, and D. R. Webster, "Prediction of cardiovascular risk factors from retinal fundus photographs via deep learning," *Nature Biomedical Engineering*, vol. 2, no. 3, p. 158, 2018.
- [9] M. N. Bajwa, M. I. Malik, S. A. Siddiqui, A. Dengel, F. Shafait, W. Neumeier, and S. Ahmed, "Two-stage framework for optic disc localization and glaucoma classification in retinal fundus images using deep learning," *BMC medical informatics and decision making*, vol. 19, no. 1, p. 136, 2019.
- [10] G. An, K. Omodaka, K. Hashimoto, S. Tsuda, Y. Shiga, N. Takada, T. Kikawa, H. Yokota, M. Akiba, and T. Nakazawa, "Glaucoma diagnosis with machine learning based on optical coherence tomography and color fundus images," *Journal of healthcare engineering*, vol. 2019, 2019.
- [11] Ş. S. Kucur, G. Hollo, and R. Sznitman, "A deep learning approach to automatic detection of early glaucoma from visual fields," *PLoS one*, vol. 13, no. 11, 2018.
- [12] M. Abramoff and C. N. Kay, "Chapter 6 - image processing," in *Retina (Fifth Edition)*, fifth edition ed., S. J. Ryan, S. R. Sadda, D. R. Hinton, A. P. Schachar, S. R. Sadda, C. Wilkinson, P. Wiedemann, and A. P. Schachar, Eds. London: W.B. Saunders, 2013, pp. 151 – 176. [Online]. Available: <http://www.sciencedirect.com/science/article/pii/B9781455707379000060>
- [13] Z. Zhang, F. S. Yin, J. Liu, W. K. Wong, N. M. Tan, B. H. Lee, J. Cheng, and T. Y. Wong, "Origa-light: An online retinal fundus image database for glaucoma analysis and research," in *2010 Annual International Conference of the IEEE Engineering in Medicine and Biology*. IEEE, 2010, pp. 3065–3068.
- [14] A. Diaz-Pinto, S. Morales, V. Naranjo, T. Köhler, J. M. Mossi, and A. Navea, "Cnns for automatic glaucoma assessment using fundus images: an extensive validation," *Biomedical engineering online*, vol. 18, no. 1, p. 29, 2019.
- [15] Z. Li, Y. He, S. Keel, W. Meng, R. T. Chang, and M. He, "Efficacy of a deep learning system for detecting glaucomatous optic neuropathy based on color fundus photographs," *Ophthalmology*, vol. 125, no. 8, pp. 1199–1206, 2018.
- [16] D. C. Hood and C. G. De Moraes, "Efficacy of a deep learning system for detecting glaucomatous optic neuropathy based on color fundus photographs," *Ophthalmology*, vol. 125, no. 8, pp. 1207–1208, 2018.
- [17] F. Fumero, S. Alayón, J. L. Sanchez, J. Sigut, and M. Gonzalez-Hernandez, "Rim-one: An open retinal image database for optic nerve evaluation," in *2011 24th international symposium on computer-based medical systems (CBMS)*. IEEE, 2011, pp. 1–6.
- [18] A. Almazroa, S. Alodhayb, E. Osman, E. Ramadan, M. Hummadi, M. Dlaim, M. Alkatee, K. Raahemifar, and V. Lakshminarayanan, "Retinal fundus images for glaucoma analysis: the riga dataset," in *Medical Imaging 2018: Imaging Informatics for Healthcare, Research, and Applications*, vol. 10579. International Society for Optics and Photonics, 2018, p. 105790B.
- [19] E. Decencière, X. Zhang, G. Cazuguel, B. Lay, B. Cochener, C. Trone, P. Gain, R. Ordonez, P. Massin, A. Erginay *et al.*, "Feedback on a publicly distributed image database: the messidor database," *Image Analysis & Stereology*, vol. 33, no. 3, pp. 231–234, 2014.
- [20] J. I. Orlando, H. Fu, J. B. Breda, K. van Keer, D. R. Bathula, A. Diaz-Pinto, R. Fang, P.-A. Heng, J. Kim, J. Lee *et al.*, "Refuge challenge: A unified framework for evaluating automated methods for glaucoma assessment from fundus photographs," *Medical image analysis*, vol. 59, p. 101570, 2020.
- [21] A. Almazroa, W. Sun, S. Alodhayb, K. Raahemifar, and V. Lakshminarayanan, "Optic disc segmentation for glaucoma screening system using fundus images," *Clinical ophthalmology (Auckland, NZ)*, vol. 11, 2017.
- [22] B. Al-Bander, B. M. Williams, W. Al-Nuaimy, M. A. Al-Taei, H. Pratt, and Y. Zheng, "Dense fully convolutional segmentation of the optic disc and cup in colour fundus for glaucoma diagnosis," *Symmetry*, vol. 10, no. 4, p. 87, 2018.
- [23] O. Ronneberger, P. Fischer, and T. Brox, "U-net: Convolutional networks for biomedical image segmentation," in *International Conference on Medical image computing and computer-assisted intervention*. Springer, 2015, pp. 234–241.
- [24] H. Fu, J. Cheng, Y. Xu, D. W. K. Wong, J. Liu, and X. Cao, "Joint optic disc and cup segmentation based on multi-label deep network and polar transformation," *IEEE transactions on medical imaging*, vol. 37, no. 7, pp. 1597–1605, 2018.
- [25] S. Ren, K. He, R. Girshick, and J. Sun, "Faster r-cnn: Towards real-time object detection with region proposal networks," in *Advances in neural information processing systems*, 2015, pp. 91–99.
- [26] M. Baskaran, R. C. Foo, C.-Y. Cheng, A. K. Narayanaswamy, Y.-F. Zheng, R. Wu, S.-M. Saw, P. J. Foster, T.-Y. Wong, and T. Aung, "The prevalence and types of glaucoma in an urban chinese population: the singapore chinese eye study," *JAMA ophthalmology*, vol. 133, no. 8, pp. 874–880, 2015.
- [27] U. Raghavendra, H. Fujita, S. V. Bhandary, A. Gudigar, J. H. Tan, and U. R. Acharya, "Deep convolution neural network for accurate diagnosis of glaucoma using digital fundus images," *Information Sciences*, vol. 441, pp. 41–49, 2018.
- [28] B. Al-Bander, W. Al-Nuaimy, M. A. Al-Taei, and Y. Zheng, "Automated glaucoma diagnosis using deep learning approach," in *2017 14th International Multi-Conference on Systems, Signals & Devices (SSD)*. IEEE, 2017, pp. 207–210.
- [29] B. C. Russell, A. Torralba, K. P. Murphy, and W. T. Freeman, "Labelme: a database and web-based tool for image annotation," *International journal of computer vision*, vol. 77, no. 1-3, pp. 157–173, 2008.
- [30] K. He, G. Gkioxari, P. Dollár, and R. Girshick, "Mask r-cnn," in *Proceedings of the IEEE international conference on computer vision*, 2017, pp. 2961–2969.
- [31] K. He, X. Zhang, S. Ren, and J. Sun, "Deep residual learning for image recognition," in *Proceedings of the IEEE conference on computer vision and pattern recognition*, 2016, pp. 770–778.
- [32] A. Krizhevsky, I. Sutskever, and G. E. Hinton, "Imagenet classification with deep convolutional neural networks," in *Advances in neural information processing systems*, 2012, pp. 1097–1105.